

Supplementary Online Content

Siebers AG, Klinkhamer PJJM, Grefte JMM, et al. Comparison of Liquid-Based Cytology With Conventional Cytology for Detection of Cervical Cancer Precursors: A Randomized Controlled Trial. *JAMA*. 2009;302(16):1757-1764.

eFigure. Flowchart of the Follow-up Outcomes of Abnormal Cytological Test Results (Intention to Treat)

This supplementary material has been provided by the authors to give readers additional information about their work.

eFigure. Flowchart of the Follow-up Outcomes of Abnormal Cytological Test Results (Intention to Treat)



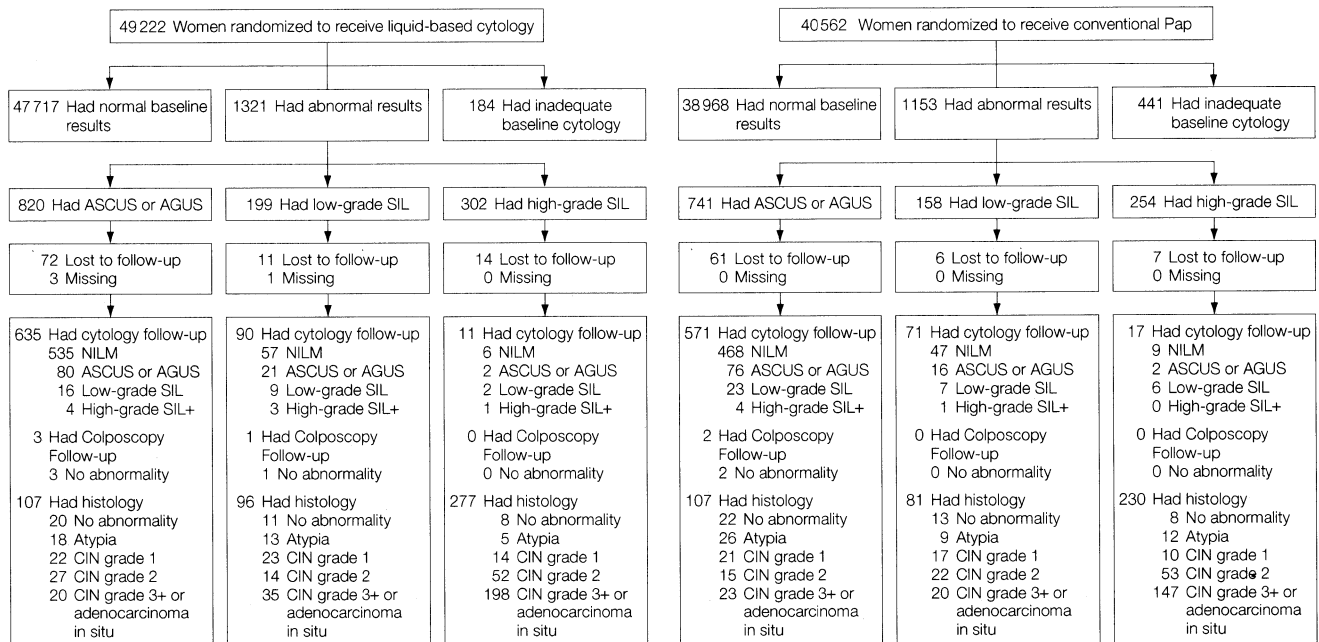

ASCUS or AGIS indicates atypical squamous or glandular cells of undetermined significance; CIN, cervical intraepithelial neoplasia; NILM, negative for intraepithelial lesion and malignancy; SIL, squamous intraepithelial lesion.